B

Dorsolateral bump on gut similar to *Artedius* but does not develop into a distinct diverticula

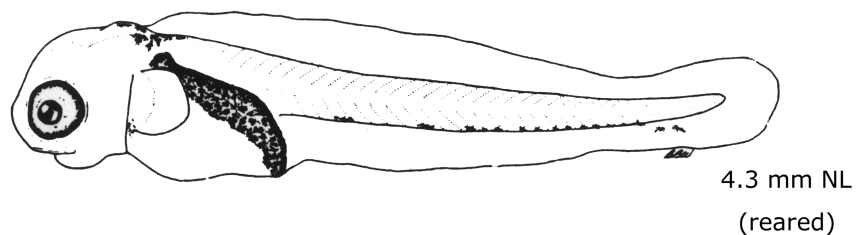

A



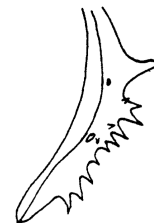

Preopercular spines  
-dorsalmost spine  
larger than the rest

C



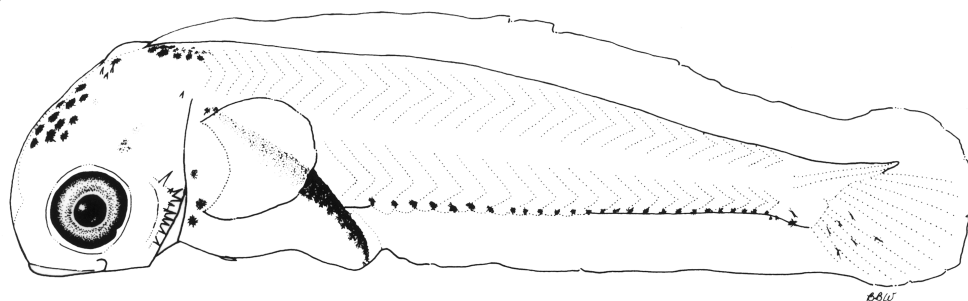

6.9 mm NL  
(reared)

D



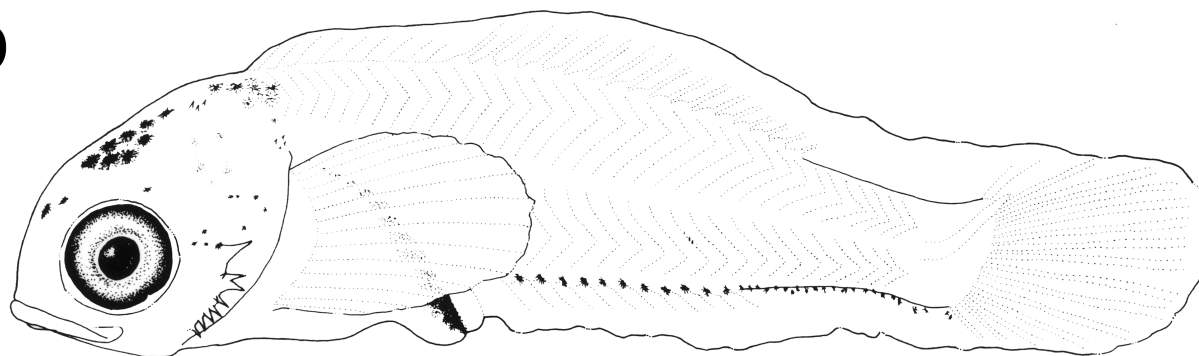

7.8 mm SL  
(reared)