B

Lack of head and nape pigment

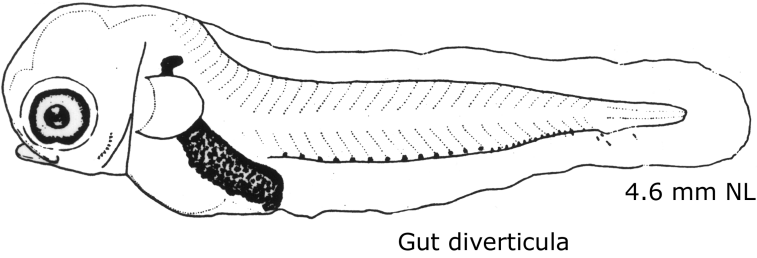

A



Preopercular spines
-dorsalmost and middle
spines slightly larger than
the rest

C



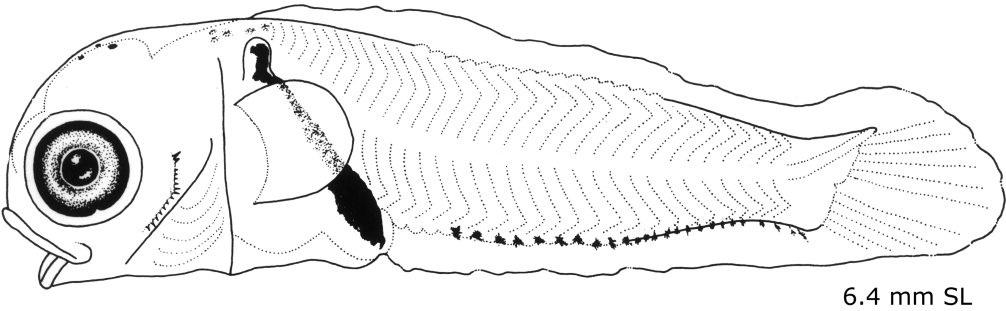

D

Brain pigment



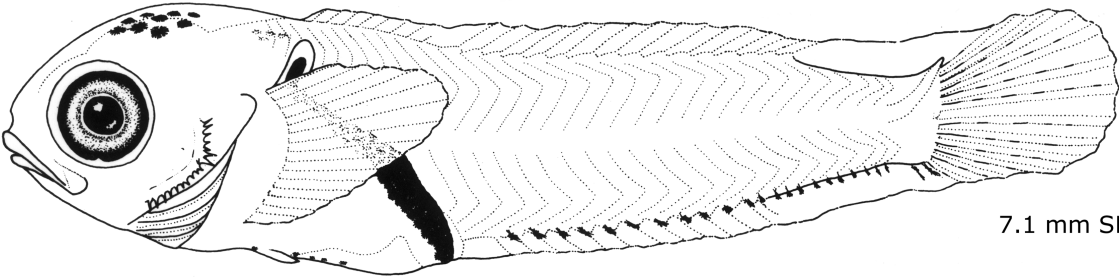

E

