B



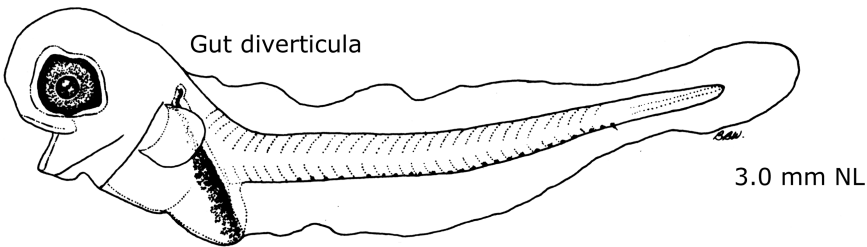

Heavy dorsolateral pigment on gut surface

A



Preopercular spines  
-dorsalmost middle  
and ventralmost spines  
larger than the rest

C



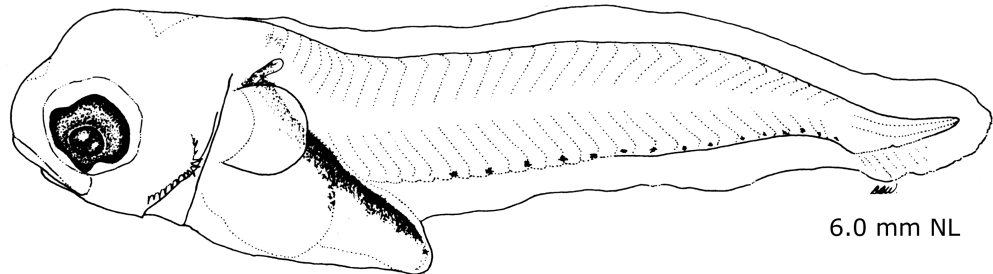

Occurrence of nape pigment is irregular

D



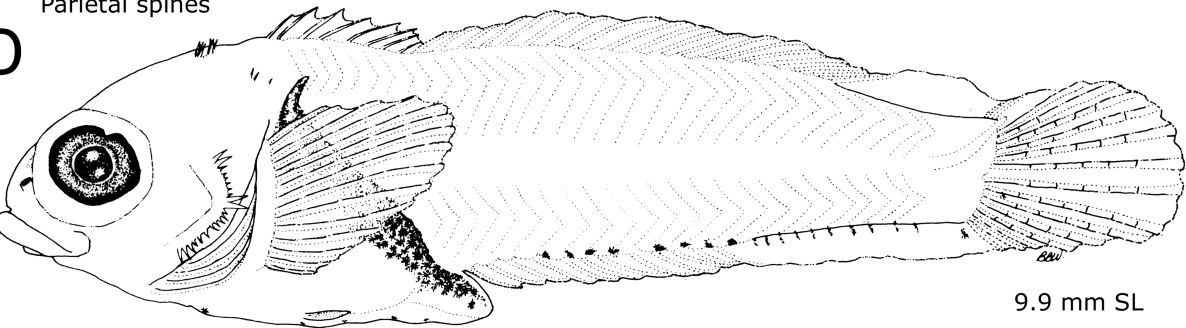

E

